

Open Access: Full open access to this and thousands of other papers at http://www.la-press.com.

# Clinical Medicine Insights: Cardiology

Supplementary Issue: Structural Heart Disease: Research and Practice in Coronary, Structural, Adult Congenital and Peripheral Vascular Cardiology

# Cardiac Sarcoidosis: Clinical Manifestations, Imaging Characteristics, and Therapeutic Approach

## Brian A. Houston<sup>1</sup> and Monica Mukherjee<sup>2</sup>

<sup>1</sup>Division of Cardiology, Department of Medicine, Johns Hopkins Hospital, Baltimore, MD, USA. <sup>2</sup>Division of Cardiology, Department of Medicine, Johns Hopkins Bayview Medical Center, Baltimore, MD, USA.

ABSTRACT: Sarcoidosis is a multi-system disease pathologically characterized by the accumulation of T-lymphocytes and mononuclear phagocytes into the *sine qua non* pathologic structure of the noncaseating granuloma. Cardiac involvement remains a key source of morbidity and mortality in sarcoidosis. Definitive diagnosis of cardiac sarcoidosis, particularly early enough in the disease course to provide maximal therapeutic impact, has proven a particularly difficult challenge. However, major advancements in imaging techniques have been made in the last decade. Advancements in imaging modalities including echocardiography, nuclear spectroscopy, positron emission tomography, and magnetic resonance imaging all have improved our ability to diagnose cardiac sarcoidosis, and in many cases to provide a more accurate prognosis and thus targeted therapy. Likewise, therapy for cardiac sarcoidosis is beginning to advance past a "steroids-only" approach, as novel immunosuppressant agents provide effective steroid-sparing options. The following focused review will provide a brief discussion of the epidemiology and clinical presentation of cardiac sarcoidosis followed by a discussion of up-to-date imaging modalities employed in its assessment and therapeutic approaches.

KEYWORDS: cardiac sarcoidosis, cardiac imaging, cardiac MRI

SUPPLEMENT: Structural Heart Disease: Research and Practice in Coronary, Structural, Adult Congenital and Peripheral Vascular Cardiology

CITATION: Houston and Mukherjee. Cardiac Sarcoidosis: Clinical Manifestations, Imaging Characteristics, and Therapeutic Approach. Clinical Medicine Insights: Cardiology 2014:8(S1) 31–37 doi: 10.4137/CMC.S15713.

RECEIVED: August 10, 2014. RESUBMITTED: October 12, 2014. ACCEPTED FOR PUBLICATION: October 21, 2014

ACADEMIC EDITOR: Thomas Vanhecke, Editor in Chief

TYPE: Review

FUNDING: Authors disclose no funding sources.

COMPETING INTERESTS: Authors disclose no potential conflicts of interest

COPYRIGHT: © the authors, publisher and licensee Libertas Academica Limited. This is an open-access article distributed under the terms of the Creative Commons CC-BY-NC 3.0 License

CORRESPONDENCE: bhousto2@jhmi.edu

Paper subject to independent expert blind peer review by minimum of two reviewers. All editorial decisions made by independent academic editor. Upon submission manuscript was subject to anti-plagiarism scanning. Prior to publication all authors have given signed confirmation of agreement to article publication and compliance with all applicable ethical and legal requirements, including the accuracy of author and contributor information, disclosure of competing interests and funding sources, compliance with ethical requirements relating to human and animal study participants, and compliance with any copyright requirements of third parties. This journal is a member of the Committee on Publication Ethics (COPE).

#### Introduction

In 1875, Jonathan Hutchinson published a case of an odd disease that he "believe[d], [had] hitherto escaped special recognition." In retrospect, this likely represented the first published case of sarcoidosis. However, Hutchinson would have to await his 1898 publication of a case of cutaneous sarcoidosis (famously dubbed *Mortimer's Malady* after the afflicted patient)<sup>1</sup> and similar reports by Ernest Besnier and Caesar Boeck<sup>2</sup> before the medical community began to acknowledge the presence of this singularly challenging disease.

While our understanding of sarcoidosis has certainly expanded since Dr. Hutchinson's time, much about this disease remains unknown. There exist many excellent, compre-

hensive reviews of sarcoidosis as a multisystemic disease.<sup>3,4</sup> However, given the oft dire consequences of cardiac involvement with sarcoidosis and the rapid acceleration of cardiac imaging technology, we feel that a review encompassing this topic will be valuable and timely. In this focused review, we provide a brief discussion of the epidemiology and evercapricious clinical presentation of cardiac sarcoidosis (CS) followed by a discussion of imaging modalities employed in its assessment.

#### Clinical Presentation and Diagnostic Criteria

Sarcoidosis is a chronic multisystem disorder of unknown etiology. It is universally characterized by the accumulation of T-lymphocytes and mononuclear phagocytes into the sine qua



non pathologic structure of the noncaseating granuloma.<sup>3,5</sup> Other organ systems may be involved, though those most commonly affected include the lung, lymph nodes, skin, eye, and the central nervous system. Given the multisystem nature of the disease, its systemic presentations are myriad. Even the cardiac manifestations of the disease vary widely from patient to patient. Most common cardiac presentations can be divided into arrhythmic, cardiomyopathic, and pericardial groups (Table 1).<sup>5–8</sup> Other rarely reported manifestations include direct granulomatous involvement of any of the four cardiac valves,<sup>9</sup> coronary artery granulomatous disease causing myocardial ischemia,<sup>10</sup> constrictive pericarditis,<sup>11</sup> and intracardiac masses. Of note, the presence of cardiomyopathy with left ventricular ejection fraction (LVEF) <50% and clinical heart failure carries a particularly poor prognosis.<sup>12,13</sup>

Given the multifaceted clinical manifestations of this disease, diagnosis is challenging. In 2006, the Japanese Ministry of Health and Welfare established guidelines for diagnosis based on either histology or clinical characteristics (Table 2). While useful, these guidelines are not universally accepted and are often maligned as lacking specificity and sensitivity while also failing to account for advances in diagnostic techniques. 15,16

### **Epidemiology**

The annual incidence of sarcoidosis in the United States is 10.9 per 100,000 in whites and 35.5 per 100,000 in African Americans. Women between the ages of 20 and 40 carry the highest incidence of systemic sarcoidosis, though myocardial involvement seems to carry no gender predilection. Based on autopsy studies, 20–30% of all patients with sarcoidosis have pathologic cardiac involvement, though only approximately 3–5% of all sarcoid patients will have clinically evident cardiac

Table 1. Clinical Manifestations of Cardiac Sarcoidosis.

CLINICAL MANIFESTATION	REPORTED
	PREVALENCE
Arrythmias	
AV block	26-62%
Bundle Branch Block	12–61%
Supraventricular Tachycardia	0–15%
Ventricular Tachycardia	2–42%
Sudden Cardiac Death	12–65%
Cardiomyopathy	
Congestive heart failure  Left ventricular systolic failure  Heart failure with preserved ejection fraction or restrictive disease  Right ventricular failure secondary to pulmonary disease	10–30%
Pericardial	
Pericardial effusiondetected by echo (common)     Pericarditis (rare)	20%

involvement.<sup>18</sup> It is thus likely that many cases of CS go clinically unrecognized. This is not without prognostic implications – cardiac involvement accounts for as much as 25% of all deaths from sarcoidosis in the United States and as much as 85% of deaths in Japanese patients with sarcoidosis (where CS has an unusually high incidence, up to 58% of all sarcoid patients in Japan have cardiac involvement).<sup>19</sup>

#### **Imaging**

Echocardiography. Echocardiographic abnormalities are reported in 24-77% of CS patients. 13,16,20 While echocardiographic findings are often nonspecific (dilated cardiomyopathy, mild wall thickening, diastolic dysfunction, pericardial effusions, ventricular aneurysms), the presence of abnormalities in a patient with known extracardiac sarcoidosis should strongly suggest CS. Even subtle abnormalities in diastolic flow patterns in a patient with extracardiac sarcoidosis should prompt further investigation. One study found that 14% of patients with pulmonary sarcoidosis (and no known cardiac involvement) had diastolic dysfunction ultimately attributed to CS.<sup>21</sup> The same small series suggested that the most common echocardiographic pattern of diastolic dysfunction seen in early CS (prolonged isovolumic relaxation time and reversed E:A Doppler ratio) points toward an abnormality of left ventricular (LV) active relaxation rather than merely diminished compliance, and that diastolic dysfunction often precedes any systolic impairment.<sup>21</sup> Some more specific findings include focal thinning of the basal anterior septum (Fig. 1), regional wall motion abnormalities not in a coronary artery distribution, or a focal intracardiac mass (caused by a large granuloma).<sup>22</sup>

While the presence of the above-noted echocardiographic abnormalities (prolonged isovolumic relaxation time and reversed *E:A* Doppler ratio) is diagnostically and prognostically important if seen in a patient with known extracardiac sarcoidosis, they lack both specificity and sensitivity to accurately diagnose early cardiac involvement when therapy holds the greatest benefit. Recently, cyclic variation of integrated backscatter has been used to evaluate the acoustic properties of the myocardium and detect CS.<sup>23</sup> Impaired longitudinal strain and strain rate have also been reported as valuable diagnostic clues to the early diagnosis of CS.<sup>24–26</sup> Despite these advances, no single echocardiographic abnormality is specific enough to diagnose CS – further diagnostic studies are invariably required.

Radionuclide studies. Resting perfusion scintigraphy employing either thallium-201 (<sup>201</sup>Th) or technetium-99 m (<sup>99m</sup>Tc) may show areas of decreased uptake in patients with CS<sup>27</sup> (Fig. 2). Fibrogranulomatous replacement, <sup>28</sup> regional metabolic abnormalities, <sup>29</sup> or microvascular vasoconstriction <sup>30</sup> may all play a role in these defects. CS may demonstrate the property of *reverse perfusion* – defects related to CS often improve with exercise or vasodilator infusion. <sup>27,31</sup> In one study of 13 patients, the degree of reverse perfusion was correlated with the degree of clinical and imaging improvement after



Table 2. Guidelines for CS according to the Japanese Ministry of Health and Welfare, 2006.

DIAGNOSTIC CATEGORY	CRITERIA	COMMENTS
Histologic Diagnosis Group	Endomyocardial biopsy demonstrates noncaseatingepithelioid cell granulomata with histological or clinical diagnosis of extracardiac sarcoidosis	
Clinical Diagnosis Group*	Negative endomyocardial biopsy     Presence of histologic or clinical extracardiac sarcoid	
Major Clinical Criteria		
	Advanced atrioventricular block	<ul> <li>Unclear what constitutes "advanced" (II? III?) or if paroxysmal block is included.</li> <li>First degree block also commonly seen in CS**</li> </ul>
	Basal thinning of the interventricular septum	<ul> <li>Imaging modality not specified (Echo? MR? Nuclear imaging?)</li> <li>Specific thickness not specified (11 mm? 12 mm?)</li> </ul>
	Positive cardiac gallium uptake	Not used commonly – now routinely replaced by PET
	Depressed left ventricular ejection fraction (<50%)	Modality not specificed
Minor Clinical Criteria		
	Abnormal ECG findings  Ventricular arrhythmias  Right bundle branch block  Axis deviation  Abnormal Q-wave	Atrial arrhythmias (sinus tachycardia or sinus exit block) commonly seen in CS excluded     Abnormal repolarization excluded
	Abnormal echocardiography Regional wall motion abnormalities Morphologic abnormality	<ul><li>Valvular abnormalities excluded</li><li>Pericardial abnormalities excluded</li></ul>
	Nuclear perfusion defect detected	Reverse perfusion pattern (commonly seen) excluded
	Delayed gadolinium enhancement noted on cardiac MRI	Localization and early enhancement not mentioned
	Endomyocardial biopsy showing interstitial fibrosis or monocyte infiltration over moderate grade	"Moderate grade" not defined

Notes: \*Requires two or more major criteria, or one major criterion and two or more minor criteria. \*\*CS = cardiac sarcoidosis.

treatment with corticosteroids.<sup>28</sup> The sensitivity with <sup>99m</sup>Tc appears superior to <sup>201</sup>Th (65% vs 46% in one direct comparison study).<sup>28</sup> Both appear quite specific, with one study reporting 100% specificity when comparing <sup>99m</sup>Tc radionuclide studies

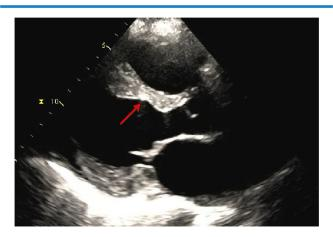

**Figure 1.** Echocardiogram, parasternal long axis view, of a 33-year-old patient with CS. Note the thinned, notched aneurysmal segment in the basal anteroseptal wall (red arrow).

with the earlier Japanese Ministry of Health and Welfare guidelines from  $1993.^{32}$ 

Gallium-67 (<sup>67</sup>Ga) accumulates in areas of active inflammation, and thus, has been employed in the detection of CS. However, as noted above, many areas of cardiac involvement are free of inflammation and consist only of fibrogranulomatous scar (which will not be detected by <sup>67</sup>Ga).<sup>27</sup> The sensitivity of <sup>67</sup>Ga scintigraphy is thus lower than other radionuclides – estimated at 18–50%.<sup>33</sup> Also, uptake from near the heart (mediastinal lymph nodes or lung) is sometimes problematic. In a study of 25 patients with CS, active <sup>67</sup>Ga uptake was more common in patients with ventricular tachyarrhythmias.<sup>34</sup> Similar findings have been described for atrioventricular (AV) block.<sup>35</sup> Recently, cardiac MRI and PET imaging techniques have replaced radionuclide studies because of their superior diagnostic performance.

**Positron emission tomography.** Inflammatory cells demonstrate increased metabolic requirements and glucose uptakes. PET scanning using 18F-fluorodeoxyglucose (FDG) takes advantage of this property to detect areas of active myocardial inflammation in cases of CS<sup>36</sup> (Fig. 3). Simultaneous perfusion stress imaging is often conducted to exclude





**Figure 2.** <sup>99m</sup>Tc scan demonstrating perfusion defects in the anterobasal, septal, inferior, and inferolateral LV walls in a patient with CS.

significant coronary artery disease. Studies have shown that 18F-FDG PET is superior to <sup>201</sup>Th, <sup>99m</sup>Tc, and gallium scanning in detecting early stages of cardiac involvement. <sup>27,37</sup> In several small studies, PET has been found to have an excellent sensitivity (82–100%), <sup>27,38,39</sup> though it carries a highly variable specificity (39–91%) <sup>27,32,33</sup> when compared to the 2006 Japanese Ministry criteria. The high variation in specificity may be related to the poor performance of the Japanese Ministry criteria as a gold standard. Small case series also support the notion that an improvement (reduction) in 18F-FDG uptake on PET scanning after therapy is correlated with a clinical improvement. <sup>40–42</sup> PET scanning can provide a sensitive and relatively specific diagnostic modality for patients unable to undergo cardiac MRI because of the presence of a pacemaker, intracardiac defibrillator, or severe renal dysfunction.

Cardiac magnetic resonance imaging. Given its high spatial resolution and excellent performance characteristics,

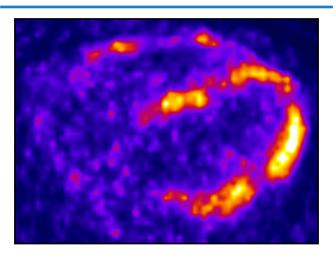

**Figure 3.** FDG PET demonstrating diffuse, patchy, and intense FDG uptake throughout the left and right ventricular walls in the same patient with CS.

cardiac magnetic resonance imaging (CMR) with gadolinium enhancement is increasingly being shown to be the technique of choice for the evaluation of CS. It is capable of demonstrating both active inflammation and areas of myocardial scar. 27,43,44 Acute myocardial inflammation is evidenced by increased signal intensity on T2-weighted images representing edema (most commonly used) and early gadoliniumenhanced images (used rarely). Late gadolinium enhancement representing fibrogranulomatous scarring is often found in the midmyocardium and epicardium (as opposed to the endocardial predominance seen in ischemic disease), and shows a predilection for the basal and lateral segments of the left ventricle and the papillary muscles.<sup>27</sup> Patchy, discrete lesions in a noncoronary distribution are particularly suggestive of CS in the appropriate clinical context. Given the high spatial resolution of CMR, areas of inflammation on T2-weighted imaging or either early or delayed gadolinium enhancement can be targeted for future endomyocardial biopsy if tissue diagnosis is required. Similar to PET, improvement in gadoliniumenhanced<sup>45</sup> and T2-weighted inflammation<sup>46</sup> using CMR on post-therapy imaging studies is associated with clinical improvement.

CMR readily outperforms radionuclide imaging in terms of sensitivity. <sup>27,33</sup> In small case series, CMR provided a similar sensitivity for detection of CS when compared to PET, with a highly improved specificity. <sup>39,47</sup> In fact, it may be that CMR functions as a superior gold standard to the revised Japanese Ministry criteria. In a cohort of 81 patients with extracardiac sarcoidosis, Patel et al found that 26% were diagnosed with CS by CMR, while only 12% fulfilled 1993 Ministry criteria. <sup>48</sup> Likewise, Cheong et al showed that in a cohort of 31 patients with systemic sarcoidosis, 8 patients had late gadolinium enhancement on CMR but none met guideline criteria for CS diagnosis employing the more recent (2006) guidelines. <sup>49</sup> It is likely that a future iteration of diagnostic criteria for CS will rely heavily on CMR findings.

#### **Therapy**

Corticosteroids. As noted above, cardiac involvement with sarcoidosis carries a poor prognosis if untreated and warrants immediate initiation or escalation of immunosuppressive therapy at the time of diagnosis. Despite a paucity of randomized controlled trial data, it is widely accepted that initial therapy of CS should consist of systemic corticosteroids at moderate to high doses.<sup>22,27</sup> Small cohort studies suggest that an initial dose of at least 30 mg/day (and some authors suggest a starting dose of 1 mg/kg/day<sup>50</sup>) of oral prednisone for two to three months with a gradual tapering over the course of a year to a minimum maintenance dose of 10-20 mg every other day results in clinical improvement and reduction in negative ventricular remodeling and the risk of ventricular arrhythmia<sup>51</sup> or heart block. 13,27,50,52-56 The initial dose remains controversial; however, a retrospective analysis failed to show any difference in clinical outcome between low-dose (<30 mg/day) and



high-dose (>40 mg/day) regimens.<sup>57</sup> Some authors advocate starting with a low-dose strategy (30 mg/day) with close clinical and imaging follow-up.<sup>58</sup> Regardless of starting dose, it is clear that steroids are effective in altering the clinical course of CS. Yazaki et al found that 75 patients treated with steroids had a significantly better five-year survival compared with untreated patients (75% vs 10%).<sup>13</sup>

Historically, corticosteroid therapy was reserved for CS patients with LVEF <50%, advanced AV block, or ventricular tachyarrhythmias. However, this approach may lead to a harmful delay in therapy. Several retrospective cohort analyses have suggested that corticosteroid therapy holds the most benefit for patients who do not yet have severe LV dysfunction and patients with signs of active inflammation on imaging (edema on T2-weighted CMR or positive <sup>67</sup>Ga scans). <sup>50,55,56</sup> Early detection and treatment of CS improves clinical outcomes<sup>56</sup>; once patients progress to the burned out or fibrogranulomatous scarred phase of the disease, immunosuppressant therapy has little ability to alter the dire course of this disease. These findings argue for early and aggressive therapy with corticosteroids in patients with signs of CS and active inflammation, even in the absence of LV dysfunction or high-grade arrhythmias.

Finally, it is not uncommon for CS symptoms and signs to recur during a taper of steroids. If this occurs, experts recommend an immediate return to the initial dose (often 1 mg/kg/day of oral prednisone) until symptoms are again controlled.

Steroid-sparing immunosuppressant agents. Longterm therapy with corticosteroids is, of course, rife with side effects, making the use of steroid-sparing agents attractive. Also, CS patients may demonstrate clinical manifestations, such as worsening arrhythmias or myocardial inflammation, by imaging that are refractory to steroid therapy.<sup>57</sup> Several other immunosuppressant agents have been used with varying reports of success; none have been tested in clinical trial. Cyclophosphamide,<sup>59</sup> methotrexate,<sup>60</sup> mycophenolate mofetil, and cyclosporine have all been reported in the treatment of CS, however, with little evidence-based data on efficacy and superiority to date.<sup>58</sup> Given the relatively prolonged onset of action of these medications, however, it is recommended to start therapy while continuing concomitant steroids with eventual weaning of steroids as sparing agents demonstrate efficacy in symptom abatement.<sup>27</sup>

Recently, the pathophysiological importance of tumornecrosis factor- $\alpha$  (TNF- $\alpha$ ) in the formation of granulomata has become evident, prompting trials of infliximab (a TNF- $\alpha$  antagonist) in CS with improvement reported in myocardial inflammation by imaging as well as improved clinical outcomes. <sup>58,61,62</sup> Infliximab poses a not insignificant risk of infection, and in fact, cases of fatal disseminated cryptococcosis have been reported with the use of infliximab in a CS patient.

The refinement of PET and CMR, and the finding that clinical status tends to correlate with improvement (or lack thereof) in CMR and/or PET imaging provide a

powerful modality for assessing the efficacy of these novel immunosuppressant agents. For example, in any given patient, the recrudescence of FDG myocardial uptake on PET or inflammation on T2-weighted CMR after transitioning from corticosteroids to a steroid-sparing agent might prompt escalation of therapy or reinitiation of corticosteroids before the occurrence of a dangerous clinical event. Also, improvement in myocardial FDG uptake (PET) or inflammation on T2-weighted MRI may provide a meaningful outcome in future clinical trials of novel immunosuppressant agents.

Traditional heart failure therapies. In the patient with CS with heart failure, pharmacologic therapy should be further directed by standard heart failure guidelines with some notable cautions. Angiotensin-converting enzyme inhibitors or angiotensin receptor blockers should be used in patients with CS and reduced LV function. 19,22,27,52 Similarly, it is reasonable to add hydralazine and nitrate therapy to the pharmacologic regimen if in line with the guidelines for a given patient. However, beta-blocker therapy has been associated with precipitation of heart block, and thus, requires a circumspect approach.<sup>5,52</sup> In the patient with no evidence or history of AV nodal delay, a cautious trial of beta blockade with slow dose up-titration can be attempted. Likewise, antiarrhythmic therapy with amiodarone, often a mainstay of cardiomyopathy patients with significant ventricular or supraventricular arrhythmias, carries a panoply of potential respiratory side effects that may be particularly detrimental to patients with concomitant pulmonary sarcoid disease or right heart failure.<sup>52</sup> When used, amiodarone (and other antiarrhythmic agents) should be only employed in addition to immunosuppressant therapy and/or implantable defibrillator therapy.

The use of implantable cardioverter-defibrillators (ICDs) should follow guideline recommendations for patients with LVEF <35%. For patients with preserved LV function, defibrillator therapy should be considered if they have established or strongly suspected ventricular tachyarrhythmias.<sup>5,27</sup> Some case series suggest that programmed electrical stimulation (PES) can accurately risk stratify CS patients and predict the benefit of ICD implantation.<sup>63</sup> In a CS patient with LVEF >35% and the absence of confirmed ventricular tachyarrhythmias, it is not unreasonable to perform PES as an arbiter of their need for ICD as primary prevention, particularly in those patients with extensive myocardial involvement on imaging. Radiofrequency ablation has shown only limited success in the prevention of recurrent ventricular tachyarrhythmias in CS.64 Implantation of a permanent pacemaker should be performed for patients with high-grade AV block.

#### Conclusion

Cardiac involvement remains a morbid and potentially mortal manifestation of sarcoidosis. Clinicians must maintain a high degree of suspicion for cardiac involvement in patients with extracardiac sarcoidosis and likewise should consider CS in the patient with unexplained ventricular tachyarrhythmias,



high-degree heart block, or cardiomyopathy. Based on its superior sensitivity, specificity, and spatial resolution, CMR should be considered the diagnostic imaging test of choice for CS in those patients who can undergo magnetic resonance imaging and gadolinium administration. 18F-FDG PET remains a highly sensitive, albeit less specific, imaging modality for CS. While other radionuclide tests (201Th, 99mTc, and <sup>67</sup>Ga) may fall short of the diagnostic capabilities of CMR and PET, they remain more widely available outside of tertiary referral centers and their utility should not be forgotten. Given the important prognostic and functional information it provides, two-dimensional echocardiography remains a mainstay of imaging modality for CS diagnosis and follow-up assessment. Doppler assessment of strain and strain rate by tissue Doppler sampling has shown early promise in assessing patients for cardiac sarcoid involvement and warrants further investigation.

Despite significant advances in immunosuppressant pharmacotherapy, the backbone of therapy for CS remains systemic corticosteroids. Further study is required comparing regimens of steroid-sparing agents for CS. Ventricular arrhythmias and heart block remain a significant source of morbidity and mortality in CS, and appropriate risk stratification and implantable device consideration are warranted in all CS patients. Ultimately, management of this complex disease is best when orchestrated among a multidisciplinary team of physicians experienced with its manifestations, diagnosis, and therapy at a high-volume specialized center.

#### **Author Contributions**

Conceived the concepts: BAH, MM. Analyzed the data: BAH, MM. Wrote the first draft of the manuscript: BAH. Contributed to the writing of the manuscript: BAH, MM. Agree with manuscript results and conclusions: BAH, MM. Jointly developed the structure and arguments for the paper: BAH, MM. Made critical revisions and approved final version: MM. Both authors reviewed and approved of the final manuscript.

#### **REFERENCES**

- 1. Hutchinson J. Cases of Mortimer's malady. Arch Surg. 1898;9:307.
- Berstein M. Boeck's sarcoid: report of a case with visceral involvement. Arch Intern Med. 1929;44:721–34.
- 3. Lee LS, Rose CS, Maier LA. Sarcoidosis. N Eng J Med. 1997;336:1224-34.
- 4. Johns CJ, Scott PP, Schonfeld SA. Sarcoidosis. Annu Rev Med. 1989;40:353–71.
- Sekhri V, Sanal S, DeLorenzo LJ, Aronow WS, Maguire GP. Cardiac sarcoidosis: a comprehensive review. Arch Med Sci. 2011;7(4):546–54.
- Chapelon-Abric C, de Zuttere D, Duhaut P, et al. Cardiac sarcoidosis: a retrospective study of 41 cases. Medicine (Baltimore). 2004;83:315–34.
- Fleming HA, Bailey SM. Sarcoid heart disease. J R Coll Physicians, London. 1981;15(245-6):249-523.
- 8. Matsui Y, Iwai K, Tachibana T, et al. Clinicopathological study of fatal myocardial sarcoidosis. *Ann NY Acad Sci.* 1976;278:455–69.
- 9. Lewin RF, Mor R, Spitzer S, et al. Echocardiographic evaluation of patients with systemic sarcoidosis. *Am Heart J.* 1985;110:116–22.
- Lam CSP, Tolep KA, Metke MP, Glockner J, Cooper LT. Coronary sarcoidosis presenting as acute coronary syndrome. Clin Cardiol. 2009;32(6):E68–71.

- Garrett J, O'Neill H, Blake S. Constrictive pericarditis associated with sarcoidosis. Am Heart J. 1984;107:394.
- Mantini N, Williams B Jr, Stewart J, Rubinsztain L, Kacharava A. Cardiac sarcoid: a clinician's review on how to approach the patient with cardiac sarcoid. Clin Cardiol. 2012;35(7):410–5.
- Yazaki Y, Hongo M, Hiroyoshi Y. Cardiac sarcoidosis in Japan: treatment and prognosis. In: Sekiguchi M, Richardson PJ, eds. *Prognosis and Treatment of Cardiomyopathy and Myocarditis*. Tokyo: University of Tokyo Press; 1994:351–3.
- Diagnostic standard and guidelines for sarcoidosis. Jpn J Sarcoidosis Granulomatous Disord. 2007;27:89–102.
- 15. Sohn I. Cardiac sarcoidosis: oldies but not goodies. Korean Circ J. 2011;41(6):296-8.
- 16. Chapelon-Abric C. Cardiac sarcoidosis. Curr Opin Pulm Med. 2013;19:493-502.
- Rybicki BA, Major M, Popovich J Jr, et al. Racial differences in sarcoidosis incidence: a 5-year study in a health maintenance organization. Am J Epidemiol. 1997;145:234-41.
- Silverman KJ, Hutchins GM, Buckley BH. Cardiac sarcoid: a clinicopathologic study of 84 unselected patients with systemic sarcoidosis. *Circulation*. 1978;58:1204–11.
- 19. Doughan AR, Williams BR. Cardiac sarcoidosis. Heart. 2006;92(2):282-8.
- Burstow DJ, Tajik AJ, Bailey KR, et al. Two-dimensional echocardiographic findings in systemic sarcoidosis. Am J Cardiol. 1989;63:478–82.
- Fahy GJ, Marwick T, McCreery CJ, Quigley PJ, Maurer BJ. Doppler echocardiographic detection of left ventricular diastolic dysfunction in patients with pulmonary sarcoidosis. Chest. 1996;109(1):62–6.
- Ayyala US, Nair AP, Padilla ML. Cardiac sarcoidosis. Clin Chest Med. 2008;29:493–508.
- Hyodo E, Hozumi T, Takemoto Y, et al. Early detection of cardiac involvement in patients with sarcoidosis by a non-invasive method with ultrasonic tissue characterization. *Heart*. 2004;90:1275–80.
- Shah BN, De Villa M, Khattar RS, et al. Imaging cardiac sarcoidosis: the incremental benefit of speckle tracking echocardiography. *Echocardiography*. 2013;30(7):E213-4.
- Smedema JP. Tissue Doppler imaging in cardiac sarcoidosis. Eur J Echocardiogr. 2008;9:579–80.
- Weidemann F, Strotmann JM. Use of tissue Doppler imaging to identify and manage systemic diseases. Clin Res Cardiol. 2008;97:65–73.
- Kim JS, Judson MA, Donnino R, et al. Cardiac sarcoidosis. Am Heart J. 2009;157(1):9–21.
- Bulkley BH, Rouleau JR, Whitaker JQ, Strauss HW, Pitt B. The use of 201thallium for myocardial perfusion imaging in sarcoid heart disease. *Chest*. 1977;72:27–32.
- Le Guludec D, Menad F, Faraggi M, Weinmann P, Battesti JP, Valeyre D. Myocardial sarcoidosis. Clinical value of technetium-99 m sestamibi tomoscintigraphy. Chest. 1994;106:1675–82.
- Tellier P, Paycha F, Antony I, et al. Reversibility by dipyridamole of thallium-201 myocardial scan defects in patients with sarcoidosis. Am J Med. 1988;85:189–93.
- Tellier P, Valeyre D, Nitenberg A, Foult JM, Bedig G, Battesti JP. Cardiac sarcoidosis: reversion of myocardial perfusion abnormalities by dipyridamole. Eur J Nucl Med. 1985;11:201–4.
- 32. Okumura W, Iwasaki T, Toyama T, et al. Usefulness of fasting FDG PET in identification of cardiac sarcoidosis. *J Nucl Med.* 2004;45:1989–98.
- Tadamura E, Yamamuro M, Kubo S, et al. Effectiveness of delayed enhanced MRI for identification of cardiac sarcoidosis: comparison with radionuclide imaging. AJR Am J Roentgenol. 2005;185:110–5.
- Futamatsu H, Suzuki J, Adachi S, et al. Utility of gallium-67 scintigraphy for evaluation of cardiac sarcoidosis with ventricular tachycardia. *Int J Cardiovasc Imaging*. 2006;22(3–4):443–8.
- Banba K, Kusano KF, Nakamura K, et al. Relationship between arrythmogenesis and disease activity in cardiac sarcoidosis. Heart Rhythm. 2007;4(10):1292–9.
- Mostard RLM, van Kroonenburgh M, Drent M. The role of the PET scan in the management of sarcoidosis. Curr Opin Pulm Med. 2013;19(5):538–44.
- Sharma S. Cardiac imaging in myocardial sarcoidosis and other cardiomyopathies. Curr Opin Pulm Med. 2009;15:507–12.
- 38. Yamagishi H, Shirai N, Takagi M, et al. Identification of cardiac sarcoidosis with 13N-NH3/18F-FDG PET. J Nucl Med. 2004;44:1030–6.
- Ohira H, Tsujino I, Ishimaru S, et al. Myocardial imaging with 18F-r-2deoxyglucose positron emission tomography and magnetic resonance imaging in sarcoidosis. Eur J Nucl Med Mol Imaging. 2008;35:933–41.
- Smedema JP, Reenaers V, Geukens R. Cardiac sarcoidosis in a 60-year-old woman. Heart. 2006;92:688.
- Takeda N, Yokoyama I, Hiroi Y, et al. Positron emission tomography predicted recovery of complete A-V nodal dysfunction in a patient with cardiac sarcoidosis. *Circulation*. 2002;105:1144–5.
- Teirstein AS, Machac J, Almeida O, Lu P, Padilla ML, Iannuzzi MC. Results of 188 whole-body fluorodeoxyglucose positron emission tomography scans in 137 patients with sarcoidosis. *Chest.* 2007;132(6):1949–53.



- Matsuki M, Matsuo M. MR findings of myocardial sarcoidosis. Clin Radiol. 2000;55:323-5.
- Vignaux O. Cardiac sarcoidosis: spectrum of MRI features. AJR Am J Roentgenol. 2005;184:249–54.
- Shimada T, Shimada K, Sakane T, et al. Diagnosis of cardiac sarcoidosis and evaluation of the effects of steroid therapy by gadolinium-DTPA-enhanced magnetic resonance imaging. Am J Med. 2001;110:520–7.
- Vignaux O, Dhote R, Duboc D, et al. Clinical significance of myocardial magnetic resonance abnormalities in patients with sarcoidosis: a 1-year follow-up study. Chest. 2002;122(6):1895–901.
- Tadamura E, Yamamuro M, Kubo S, et al. Multimodality imaging of cardiac sarcoidosis before and after steroid therapy. Circulation. 2006;113:e771–3.
- Patel MR, Cawley PJ, Heitner JF, et al. Detection of myocardial damage in patients with sarcoidosis. *Circulation*. 2009;120:1969–77.
- Cheong BY, Muthupillai R, Nemeth M, et al. The utility of delayed-enhancement magnetic resonance imaging for identifying nonischemic myocardial fibrosis in asymptomatic patients with biopsy-proven systemic sarcoidosis. Sarcoidosis Vasc Diffuse Lung Dis. 2009;26(1):39–46.
- Shabetai R. Sarcoidosis and the heart. Curr Treat Options Cardiovasc Med. 2000;2(5):385-98.
- Yodogawa K, Seino Y, Ohara T, Takayama H, Katoh T, Mizuno K. Effect of corticosteroid therapy on ventricular arrhythmias in patients with cardiac sarcoidosis. *Ann Noninvasive Electrocardiol*. 2011;16(2):140–7.
- Habersberger J, Manins V, Taylor AJ. Cardiac sarcoidosis. Intern Med J. 2008;38:270-7.
- Kato Y, Morimoto S, Uemura A, Hiramitsu S, Ito T, Hishida H. Efficacy of corticosteroids in sarcoidosis presenting with atrioventricular block. Sarcoidosis Vasc Diffuse Lung Dis. 2003;20(2):133–7.

- Yodogawa K, Seino Y, Shiomura R, et al. Recovery of atrioventricular block following steroid therapy in patients with cardiac sarcoidosis. *J Cardiol*. 2013;62(5):320–5.
- Chiu CZ, Nakatani S, Zhang G, et al. Prevention of left ventricular remodeling by long-term corticosteroid therapy in patients with cardiac sarcoidosis. Am J Cardiol. 2005;95:143–6.
- Stanton C, Mookadam F, Cha S, et al. Greater symptom duration predicts response to immunomodulatory therapy in dilated cardiomyopathy. *Circulation*. 2001;103:133–7.
- Yazaki Y, Isobe M, Hiroe M, et al; Central Japan Heart Study Group. Prognostic determinants of long-term survival in Japanese patients with cardiac sarcoidosis treated with prednisone. *Am J Cardiol*. 2001;88:1006–10.
- Beegle SH, Barba K, Gobunsuy R, Judson M. Current and emerging pharmacological treatments for sarcoidosis: a review. Drug Des Devel Ther. 2013;7:325–38.
- Demeter SL. Myocardial sarcoidosis unresponsive to steroids: treatment with cyclophosphamide. Chest. 1988;94:202–3.
- Baughman RP, Ohmichi M, Lower EE. Combination therapy for sarcoidosis. Sarcoidosis Vasc Diffuse Lung Dis. 2001;18:133–7.
- Uthman I, Touma Z, Khoury M. Cardiac sarcoidosis responding to monotherapy with infliximab. Clin Rheumatol. 2007;26:2001–3.
- Baughman RP, Lower EE. Infliximab for refractory sarcoidosis. Sarcoidosis Vasc Diffuse Lung Dis. 2001;18:70–4.
- 63. Aizer A, Stern EH, Gomes JA, Teirstein AS, Eckart RE, Mehta D. Usefulness of programmed stimulation in predicting future arrhythmic events in patients with cardiac sarcoidosis. *Am J Cardiol.* 2005;96:276–82.
- Koplan BA, Soejima K, Baughman K, Epstein LM, Stevenson WG. Refractory ventricular tachycardia secondary to cardiac sarcoid: electrophysiologic characteristics, mapping, and ablation. *Heart Rhythm*. 2006;3(8):924–9.