Ophthalmology and Eye Diseases



OPEN ACCESS

Full open access to this and thousands of other papers at http://www.la-press.com.

CASE REPORT

Radiographic and Histological Findings in an Atypical Orbital Myxoma

BP. Bielory¹, NM. Mirani², MT. Barry³ and RE. Turbin⁴

¹Research Fellow, Bascom Palmer Eye Institute, University of Miami, Miami, Florida, ²Professor of Pathology and Laboratory Medicine, UMDNJ-New Jersey Medical School. Newark, NJ, ³Associate Professor Department of Radiology, UMDNJ-New Jersey Medical School. Newark, NJ, ⁴Associate Professor of Ophthalmology, UMDNJ-New Jersey Medical School. Newark, NJ. Corresponding author email: turbinre@umdnj.edu

Abstract: Myxomas are rare neoplasms of mesenchymal origin. Diagnostic evaluation requires histopathological confirmation. We report a rare case of atypical orbital myxoma with radiographic and histopathological correlation.

Keywords: atypical myxoma, orbital, myxoid

Ophthalmology and Eye Diseases 2011:3 55-59

doi: 10.4137/OED.S7498

This article is available from http://www.la-press.com.

© the author(s), publisher and licensee Libertas Academica Ltd.

This is an open access article. Unrestricted non-commercial use is permitted provided the original work is properly cited.



A 40 year old, previously healthy female complained of retro-orbital pressure, recurrent upper eyelid swelling, photophobia, headache and an increasingly protruding left eye of 3 months duration. She had experienced more subtle signs of orbital congestion for approximately a year. Her past medical history was unremarkable, and no extra-orbital manifestations had been reported.

General physical exam was normal without any appreciable skin lesions. Uncorrected visual acuity was 20/20 in both eyes. Her pupils were symmetric, briskly reactive to light, and without relative afferent pupil defect. Evaluation of extraocular movements, slit lamp bimicroscopic examination, and indirect ophthalmoscopy were unremarkable. Intraocular pressures were 16 mm OD and 23 mm OS.

Orbital evaluation confirmed 3 mm of left hypoglobus and 6 mm of axial non-pulsatile proptosis. There was mild non-erythematous edema of the left upper and lower eyelids, increased resistance to retropulsion, but no discreet palpable mass.

Preoperative contrast enhanced computed tomography (CT) of the orbits revealed a minimally enhancing soft tissue mass in the intraconal left orbit. The mass had ill-defined borders and was located primarily inferolaterally, inseparable from the inferior and lateral rectus muscles and extended to the inferior orbital fissure. The optic nerve was separate from the mass but deviated medially. There was no obvious bone involvement (Fig. 1). On MRI, the mass demonstrated isotense signal intensity to muscle on T1-weighted images, markedly increased signal intensity on T2 weighted images and heterogeneous enhancement on gadolinium-enhanced T1 weighted images with fat saturation.

The patient underwent an inferior-lateral orbitotomy via swinging eyelid incision (Fig. 2), after a fine needle aspiration biopsy revealed "neoplastic cells of an undetermined origin." An indistinct purple mass with the consistency of friable mucosa intermixed with stringy mucoid-like material was encountered and dissected in a piecemeal fashion from the orbital fat with pituitary forceps. Histopathological examination of the mass revealed a myxoid lesion around extraocular skeletal muscle. (Fig. 3A) The lesion exhibited a patternless yet focal and fascicular spindle cell neoplasm with short tapering nuclei

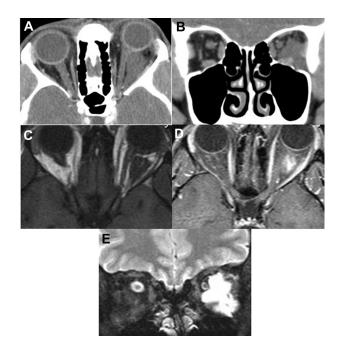

Figure 1. Preoperative Diagnostic Imaging. (**A**) Axial contrast enhanced CT illustrating left intraconal soft tissue mass (**B**) Coronal CT of infiltrative mass inseparate from inferior and lateral rectus muscles. (**C**) Axial T1 weighted-image (WI) without contrast with intraconal mass hypointense to orbital fat (**D**) Axial T1 WI with fat suppression and contrast demonstrates hetereogenous enhancement (**E**) Coronal T2 WI demonstrates hyperintense signal with irregular borders and mass effect on the left optic nerve.

and indistinct cytoplasm. (Fig. 3B) These cells were distributed in a copious myxoid matrix containing a small number of capillaries. Mild nuclear hyperchromasia was present without any significant pleomorphism and mitotic activity was not easily visualized. The neoplastic cells were immunoreactive to vimentin (Fig. 3C) and negative to CD34, Myo D1, desmin,

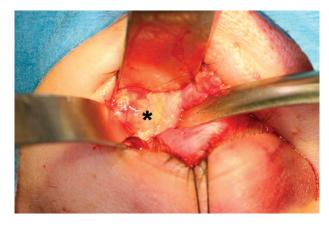

Figure 2. Intraoperative photograph, surgeon's view, depicting diffuse nature of tumor, approached using a bone-sparing infero-lateral orbitotomy.



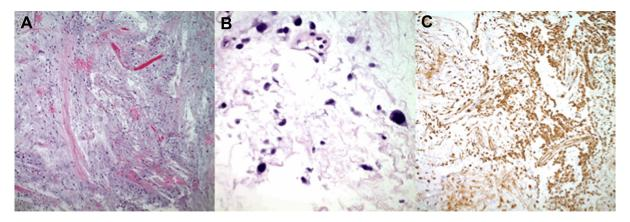

Figure 3. Histological appearance of orbital myxoma (A) Myxoid lesion around skeletal muscle (H and E stain \times 40) (B) Spindle cells with nuclear atypia and rare binucleated cells at higher magnification (H and E stain \times 400) (C) Vimentin (DAKO, Carpinteria, California) immunostain positive, confirming mesenchymal origin of tumor. (immunohistochemical stain \times 100).

factor XIIIa, SMA, ER, PR and S-100 protein. Cytogenetic study revealed a "female karyotype with multiple aberrations in four cells, finding can be seen in mesenchymal neoplasm but nonspecific to further classify the lesion". The final diagnosis was an atypical myxoid spindle cell neoplasm.

The patient has been followed with serial examinations and MR imaging for 3 years without recurrence (Fig. 4). There was normalization of the clinical examination. MRI demonstrated a small amount of residual T2 signal. The follow-up ¹⁸F-FDG PET also demonstrated uptake in the lateral aspect of the left orbit (SUV of 6.7) consistent with residual tumor. There was no evidence of increased remote FDG uptake to suggest metastatic disease.

Discussion

Myxoma is a benign neoplasm derived from connective tissue, consisting chiefly of polyhedral

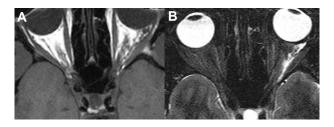

Figure 4. Postoperative MRI (2months) (**A**) Axial T1 image with mild residual signal between left optic nerve and lateral rectus. (**B**) Axial T2 with residual high signal probably representing residual myxoma.

and stellate cells that are loosely embedded in a soft mucoid matrix, thereby resembling primitive mesenchymal tissue.1 These mesenchymal derived cells develop along fibroblast cell lines that procure excess glycosaminglycans, hyaluronic acid and chodroitin sulfate that inhibit the polymerization of normal collagen fibrils.² Although myxoma may appear encapsulated owing to compression and condensation of the surrounding tissues, they lack a true capsule and are locally infiltrative. Histologically, the tumor is composed of scattered stellate or spindle-shaped cells and a few multinucleated cells in the background of myxoid stroma, rich in hyaluronidase. Nuclear atypia and mitoses are infrequent. Lymphocytes and plasmacytes are regularly found. Hemosiderin, a result of hemorrhage into the tumor, is commonly present. Myxoma cells usually express interleukin-63 and some tumor have abnormal cellular DNA content.4 Due to the tumor's high concentration of acid mucopolysaccharides and hyaluronic acid, the mucoid tissue stains red and blue with mucicarmine and Alcian blue respectively. Alcian blue also stains positive in chondromas and chondrosarcomas. While these stains are not diagnostic they can be valuable in the differential diagnosis of these mucoid-producing soft tissue tumors ⁵

While these tumors are most commonly associated with intramuscular pathologies of the heart, skin, subcutaneous tissues, and skeletal muscle, there are only a few reported cases existing within the orbit. The most common ocular presentation is in the eyelid



as a solid lesion,^{2,6–7} but cases have been described affecting the conjunctiva,^{8–11} cornea,¹² as well as in association with the Carney's complex.¹³

It is unclear why myxomas rarely involve orbital tissue. Approximately 23 cases have been described affecting the orbit and orbital bones. 5-7,14-26 However we present the first case of an orbital myxoma with nuclear atypia, an exceedingly rare finding on histopathological examination. Myxomas are true neoplasms of primitive mesenchyme that do not metastasize, but local recurrence is possible after incomplete surgical resection. Soft tissue myxomas usually present clinically as painless masses. Growth is usually slow and progressive. Occasionally, there may be a period of accelerated growth, due to myxoid degeneration in these tumors. 22

It is important to differentiate myxomas from the wide spectrum of benign neoplastic processes that show myxoid degeneration, such as, nodular fasciitis, schwanomma and neurofibromas, and malignant lesions such as myxoid chondrosarcoma and malignant fibrous histiocytoma. Unlike benign myxomas, sarcomas display areas of increased cellularity, pleomorphism, mitotic activity, and a rich vascular network. Before confirming a diagnosis of myxoma, all myxomatous tumors should have a thorough histologic evaluation for mitotic activity and an immiunohistoxhemical evaluation to eliminate the possibility of a sarcomatous component.²² Upon confirmation of the diagnosis, wide local surgical resection is the optimum treatment of choice. However there has been a report of successful medical management of the tumor with cyclophosphamide.²⁷ Incomplete excision is a common reason for tumor recurrence.

Disclosure

Author(s) have provided signed confirmations to the publisher of their compliance with all applicable legal and ethical obligations in respect to declaration of conflicts of interest, funding, authorship and contributorship, and compliance with ethical requirements in respect to treatment of human and animal test subjects. If this article contains identifiable human subject(s) author(s) were required to supply signed patient consent prior to publication. Author(s) have confirmed that the published article is unique and not under consideration nor published by any other publication and that they have consent to reproduce any copyrighted material. The peer reviewers declared no conflicts of interest.

Acknolwedgement

This work was supported in part by an unrestricted grant from Research to Prevent Blindness, New York, New York, The Eye Institute of New Jersey, Newark, and the Gene C. Coppa Memorial Fund, Newark.

References

- Kumar V, Abbas AK, et al. Robbins and Cotran: Pathologic Basis of Disease. 8th ed. 2009, Philadelphia: W. B. Saunders.
- Kyriakos M. *Tumors and tumorlike conditions of the soft tissue*. 9th ed. Anderson's Pathology, ed. K. JM. 1990, St. Lois: Mosby. 1838–928.
- Garcia-Zubiri C, Citores MJ, Yebra-Bango M. Contribution of monocytes to overproduction of interleukin-6 in a case of cardiac myxoma. *Am J Med Sci*. 2009;338(4):336–7.
- Brunicardi F, AD, Billiar T, Hunter J, Pollock R. Schwartz's Principles of Surgery. 9th ed. 2009, New York: McGraw-Hill. 1888.
- Lieb WE, Goebel HH, Wallenfang T. Myxoma of the orbit: a clinicopathologic report. Graefes Arch Clin Exp Ophthalmol, 1990;228(1):28–32.
- Krueger EG, Polifrone JC, Baum G. Retrobulbar orbital myxoma and its detection by ultrasonography. Case report. J Neurosurg. 1967;26(1):87–91.
- Blegvag O. Myxoma of the orbit. Acta Ophthalmol (Copenhagen). 1944;22: 131–40.
- Doughman DJ, Wenk RE. Epibulbar myxoma. Am J Ophthalmol. 1970; 69(3):483–5.
- Mottow-Lippa L, Tso MO, Sugar J. Conjunctival myxoma. A clinicopathologic study. *Ophthalmology*. 1983;90(12):1452–8.
- Patrinely JR, Green WR. Conjunctival myxoma. A clinicopathologic study of four cases and a review of the literature. *Arch Ophthalmol*. 1983;101(9): 1416–20.
- Pe'er J, Ilsar M, Hidayat A. Conjunctival myxoma: a case report. Br J Ophthalmol. 1984;68(9):618–22.
- 12. Bussy L. Le myxome del la corne'e. Arch Ophthalmol. 1925;42:33-8.
- 13. Carney JA. Differences between nonfamilial and familial cardiac myxoma. *Am J Surg Pathol*. 1985;9(1):53–5.
- 14. Candy EJ, Miller NR, Carson BS. Myxoma of bone involving the orbit. *Arch Ophthalmol*. 1991;109(7):919–20.
- Ducic I, et al. Maxillary infraorbital myxoma: reconstruction with vascularized temporal bone. Otolaryngol Head Neck Surg. 2003;128(3):426–7.
- Hidayat AA, et al. Myxomas and angiomyxomas of the orbit: a clinicopathologic study of 6 cases. Ophthalmology. 2007;114(5):1012–9 17.
- Maiuri F, et al. Myxoma of the skull and orbit. *Neurochirurgia (Stuttg)*. 1988;31(4):136–8.
- Mani NB, et al. MRI findings of retrobulbar myxoma—a case report. Clin Imaging. 2000;24(2):81–3.
- Maria DL, Marwa V. Myxoma of the orbit. J All India Ophthalmol Soc. 1967;15(2):75–6.
- Rambhatla S, et al. Myxoma of the orbit. *Indian J Ophthalmol*. 2003;51(1): 85–7
- Shukla SM, Naik KG. Orbital myxoma. Med J Zambia. 1980;14(3): 48–9
- Batsakis JG. Myxomas of soft tissues and the facial skeleton. Ann Otol Rhinol Laryngol. 1987;96(5):618–9.



- Ting SL, Koay CL, Ngo CT, et al. Orbital Myxoma—An Unusual Cause of Inferoorbital Mass Med J Malaysia. 2010;65(3).
- 24. Gajec S, Składzień J, Przeklasa R, et al. [Neurothekeoma of the orbit]. *Otolaryngol Pol.* 2011;65(1):54–8. [Article in Polish].
- Bajaj MS, Mehta M, Kashyap S, et al. Clinical and pathologic profile of angiomyxomas of the orbit. Ophthal Plast Reconstr Surg. 2011;27(2):76–80.
- Sánchez-Orgaz M, Grabowska A, Arbizu-Duralde A, et al. Orbital Nerve Sheath Myxoma: A Case Report. Ophthal Plast Reconstr Surg. 2011;27(4): e106-e108
- Craig NM, et al, Multiple periorbital cutaneous myxomas progressing to scleromyxedema. J Am Acad Dermatol. 1996;34(5 Pt 2):928–30.

Publish with Libertas Academica and every scientist working in your field can read your article

"I would like to say that this is the most author-friendly editing process I have experienced in over 150 publications. Thank you most sincerely."

"The communication between your staff and me has been terrific. Whenever progress is made with the manuscript, I receive notice. Quite honestly, I've never had such complete communication with a journal."

"LA is different, and hopefully represents a kind of scientific publication machinery that removes the hurdles from free flow of scientific thought."

Your paper will be:

- Available to your entire community free of charge
- Fairly and quickly peer reviewed
- Yours! You retain copyright

http://www.la-press.com