Clinical Medicine Insights: Case Reports



OPEN ACCESS

Full open access to this and thousands of other papers at http://www.la-press.com.

CASE REPORT

Bihemispheric Subcortical Infarcts in the Middle Cerebral Artery Territory

Hiroshi Kataoka¹, Masahiro Kumazawa², Tesseki Izumi¹ and Satoshi Ueno¹

¹Department of Neurology, Nara Medical University, Kashihara, Nara, Japan. ²Department of Neurology, Heisei Memorial Hospital, Kashihara, Nara, Japan. Corresponding author email: hk55@naramed-u.ac.jp

Abstract

Background and purpose: Previous studies have suggested embolic mechanisms for bihemispheric subcortical infarcts involving the anterior and posterior circulation. However, the mechanism of bihemispheric subcortical infarcts in middle cerebral artery (MCA) territories remains uncertain. We describe a patient with acute bihemispheric subcortical infarcts in restricted MCA territories suggesting an embolic mechanism.

Case description: A 62-year-old woman with a history of hypertension and hyperlipidemia suddenly presented with left hemiplegia. Diffusion-weighted and T₂-weighted magnetic resolution imaging of the brain showed multiple subcortical high intensity in the MCA territories. There were no acute infarctions in the cerebrum, brain stem, or cerebellum, including cortical lesions. The patient had no carotid, internal carotid artery, or MCA disease.

Conclusion: Bihemispheric subcortical infarcts in the MCA territory are likely to have a proximal embolic source and such infarcts could be associated with multiple subcortical infarcts due to small vessel disease.

Keywords: subcortical infarction, bihemispheric infarction, middle cerebral artery, embolic mechanism, patent foramen ovale

Clinical Medicine Insights: Case Reports 2011:4 25–28

doi: 10.4137/CCRep.S7121

This article is available from http://www.la-press.com.

© the author(s), publisher and licensee Libertas Academica Ltd.

This is an open access article. Unrestricted non-commercial use is permitted provided the original work is properly cited.



Introduction

Various mechanisms of small subcortical infarcts, such as intracranial arteriosclerosis. microatheroma, or emboli from the carotid or aortic arch or the heart, have been suggested. Multiple subcortical infarcts often include bihemispheric infarcts. Previous studies have suggested embolic mechanisms for bihemispheric subcortical infarcts involving the anterior and posterior circulation.^{1,2} However, confirmation of the mechanism of bihemispheric subcortical infarcts in middle cerebral artery (MCA) territories is difficult because bihemispheric subcortical lesions in the MCA or perforating arteries arising from M1 are distant from the site of infarction. Findings providing clues to the mechanism involved can contribute to a better understanding of etiology of multiple subcortical infarcts. We describe a patient with acute bihemispheric subcortical infarcts in restricted MCA territories suggesting an embolic mechanism.

Case Presentation

A 62-year-old woman with a history of hypertension and hyperlipidemia received a calcium-channel blocker before the onset of stroke and suddenly presented with left hemiplegia. The blood pressure was 139/60 mmHg. Diffusion-weighted and T2-weighted magnetic resolution imaging (MRI) of the brain showed multiple subcortical high intensity in the MCA territories (Fig. 1). There were no acute infarctions in the cerebrum, brain stem, or cerebellum, including cortical lesions. There were old subcortical infarcts in the anterior and middle cerebral artery territories on T1- and T2-weighted images. The results of ultrasonography of the carotid and vertebral arteries and echocardiography were normal. Electrocardiography showed no abnormal arrhythmias. MR angiography showed no stenosis or occlusion in intracranial, extracranial or cervical major arteries. Routine serum laboratory values were normal expect for hyperlipidemia. The serum levels of total cholesterol and triglycerides were 283 mg/dL and 99 mg/dL, respectively. The serum levels of thrombin-antithrombin complex and D-dimer were not elevated, and that of antithrombin-III was not decreased. Antinuclear and anti-β2-glycoprotein I antibodies were negative. The patient received intravenous ozagrel and edaravone and was subsequently

given warfarin. After 1 month, he was discharged, with mild residual signs and symptoms in the left limbs. The high-intensity areas on diffusion-weighted MRI had disappeared later (Fig. 1).

We identified three patients similar to the present case among 396 patients with acute cerebral infarcts from January 2000 through March 2010 and analyzed the risk factors for cerebrovascular diseases of three patients (Table 1). Patients 1 and 3 had a history of cerebral infarction and transient ischemic attacks, respectively. The intracranial and extracranial major vessels showed no stenosis in any patient. No patient had carotid lesions or heart disease. PFO was evident in three patients. "Heart disease" in the Table was defined as having a history of heart attack or heart disease, or as having abnormal findings such as rhythm abnormalities associated with atrial fibrillation, valvular dysfunction, or myocardial hypofunction on chest radiography, 12-lead electrocardiography, 24-Holter electrocardiography, monitoring for at least 48 hours after admission, or transthoracic Doppler echocardiography. "Carotid lesion" was defined as a causative lesion for cerebral infarction, such as at least 50% luminal stenosis3 or mobile or ulcerative plaque on carotid Doppler ultrasonography or cervical MR angiography. The risks of embolus on transesophageal echocardiography (TEE) were positive if the thoracic aorta had mobile or ulcerative plaque or complicated plaque (defined as a lesion thicker than 4.0 mm or a 3.0-mm lesion with wall irregularity)⁴ or if the heart showed left atrial or ventricular thrombus, atrial dysrhythmias, valvular strands, valvular calcification, mitral valve prolapse, spontaneous echo contrast within the left atrium,

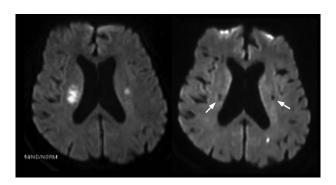

Figure 1. Diffusion-weighted magnetic resolution images of the brain, bilaterally showing high intensity in the centrum ovale (left panel). Both high-intensity regions disappeared later (right panel, white arrows). An asymptomatic high spot was also evident in the left occipital lobe.



Table 1. Characteristic clinical findings in four patients with bihemispheric subcortical infarcts in the MCA territories and risk factors for cerebrovascular diseases.

Patient	1	2	3	Present case
Age/sex	75/M	50/M	75/M	62/F
Clinical presentation	Lt. hemiparesis	Rt. hemiparesis	Dysarthria	Lt. hemiparesis
Lisk factors	HT, S	DM, S, AL	ΗŤ	HT, HL
Outcome (mRS)	4	2	1	1
Diffusion-weighted images				
Subcortical acute infarcts	3/1	1/5	1/2	2/1
(n. Lt/Rt-hemisphere)				
Lesion territory	MCA, Lt. ACA	MCA	MCA	MCA
Other acute infarct	_	_	Pons	_
Workup of risk factors				
MI stenosis on MRA	_	_	_	_
Other major vessel stenosis	_	_	_	_
on intracranial MRA				
Heart disease	_	_	_	_
Carotid lesion	_	_	_	_
Risk of embolus on TEE	+	_	_	N.D.
PFO	+	+	+	_*

Note: *Examined by only tarnsthorathic echocardiography.

Abbreviations: HT, hypertension; DM, diabetes melltus; HL, hyperlipidemia; S, ever smoking; AL, ever alcoholic; mRS, modified ranking scale MCA; middle cerebral artery; ACA, anterior cerebral artery; MRA, magnetic resonance angiography; TEE, transesophageal echocardiography; PFO, patent foramen ovale; Rt, right; Lt, left; N.D., not done; n, number.

vegetation, tumor, or atrial septal aneurysm.⁵ Patent foramen ovale (PFO) was identified by microbubble testing on TEE.

Discussion

Infarcts in this patient were located in the centrum ovale, the central white substance of the cerebral hemispheres. The centrum ovale is supplied by long medullary arteries that perforate it and course towards the upper part of the lateral ventricle. Centrum ovale infarcts have been attributed to a hemodynamic mechanism associated with ipsilateral carotid disease or artery-to-artery embolism in some patients with severe carotid disease. ^{6,7} A previous study of 12 patients with subcortical centrum ovale infarcts showed extracranial internal carotid artery (ICA) steno-occlusive lesions in 7 patients, carotid artery stenosis in 1, intracranial ICA lesions in 6, and focal or diffuse MCA main trunk stenosis in 3.7 However, our patient had no carotid, ICA, or MCA disease. In our patient, an embolic mechanism occurring more proximal than the carotid arteries is suggested.

Given that we have not identified definite embolic sources, how likely are emboli to enter the perforating arteries? One study tested embolic materials

injected into the internal carotid artery of monkeys over a 10-minute period. Histological brain sections revealed that 6% of the injected spheres entered small penetrating vessels.8 Autopsy studies have confirmed cholesterol atheromatous emboli in subcortical infarcts. 9,10 Multiple lesions occurring simultaneously in different deep perforating artery territories, found in our patient, also suggest that embolic mechanisms are likely. Bogousslavsky et al found that acute multiple bihemispheric infarcts of the anterior circulation were associated with embolisms, usually arising from the heart.² Although we did not investigate leakage between the right and left circulation in lung vessels, which can potentially cause positive results of microbubble testing on TEE, we found potential PFO in three patients. A previous study reported on a patient with bihemispheric infarcts in the anterior circulation who had PFO,4 and the potential PFO in our patients might have been associated with bihemispheric subcortical infarcts in the MCA territories. Other known risk factors for ischemic stroke, such as hypertension, hyperlipidemia, and smoking, might also be involved.

The present case might be classified as only cryptogenic stroke, but bihemispheric subcortical infarcts in the MCA territory are likely to have a proximal



embolic source; however, confirmation must await larger studies.

Disclosure

This manuscript has been read and approved by all authors. This paper is unique and is not under consideration by any other publication and has not been published elsewhere. The authors and peer reviewers of this paper report no conflicts of interest. The authors confirm that they have permission to reproduce any copyrighted material.

References

- Roh JK, Kang DW, Lee SH, Yoon BW, Chang KH. Significance of acute multiple brain infarction on diffusion-weighted imaging. Stroke. 2000;31:688–94.
- Bogousslavsky J, Bernasconi A, Kumral E. Acute multiple infarction involving the anterior circulation. Arch Neurol. 1996;53:50–7.

- Adams HP, Bendixen BH, Kappelle LJ, et al. Classification of subtype of acute ischemic stroke: definitions for use in a multicenter clinical trial. Stroke. 1993;24:35–41.
- Saito K, Moriwaki H, Oe H, et al. Mechanism of bihemispheric brain infarctions in the anterior circulation on diffusion-weighted imeges. AJNR Am Neuroradiol. 2005;26:809–14.
- Doufekias E, Segal AZ, Kizer JR. Cardiogenic and aortogenic brain embolism. *J Am Coll Cardiol*. 2008;51:1049–59.
- Bogousslavsky J, Regli F. Centrum ovale infarcts: subcortical infarction in the superficial territory of the middle cerebral artery. *Neurology*. 1992;42: 1992–8.
- Min WK, Park KK, Kim YS, et al. Atherothrombotic middle cerebral artery territory infarction: topographic diversity with common occurrence of concomitant small cortical and subcortical infarcts. Stroke. 2000;31:2055–61.
- Macdonald RL, Kowalczuk A, Johns L. Emboli enter penetrating arteries of monkey brain in relation to their size. Stroke. 1995;26:1247–50.
- Amarenco P, Duyckaerts C, Tzourio C, Hénin D, Bousser MG, Hauw JJ.
 The prevalence of ulcerated plaques in the aortic arch in patients with stroke. N Engl J Med. 1992;326:221–5.
- Soloway HB, Aronson SM. Atheromatous emboli to central nervous system. report of 16 cases. Arch Neurol. 1964;11:657–7.

Publish with Libertas Academica and every scientist working in your field can read your article

"I would like to say that this is the most author-friendly editing process I have experienced in over 150 publications. Thank you most sincerely."

"The communication between your staff and me has been terrific. Whenever progress is made with the manuscript, I receive notice. Quite honestly, I've never had such complete communication with a journal."

"LA is different, and hopefully represents a kind of scientific publication machinery that removes the hurdles from free flow of scientific thought."

Your paper will be:

- Available to your entire community free of charge
- Fairly and quickly peer reviewed
- Yours! You retain copyright

http://www.la-press.com